academicJournals

Vol. 5(3), pp. 24-28, May 2013 DOI 10.5897/CRO10.023 ISSN 2141-2553 ©2013 Academic Journals http://www.academicjournals.org/CRO

Case Report

An ancient mystery 'unearthed'!

Anuj Mishra¹*, Mohamed Hamadto², Mohamed Azzabi² and Ehtuish F. Ehtuish²

¹Department of Radiology, Libyan National Organ Transplant Program, Tripoli Central Hospital, Libya. ²Department of General Surgery, Tripoli Central Hospital, Tripoli, Libya.

Accepted 14 February, 2013

A 29-year-old female had presented to surgical out patient's department complaining of lump in the anterior abdominal wall. Ultrasound and magnetic resonance imaging revealed a solid degenerated tumor in the anterior abdominal wall. It was surgically excised and histopathology confirmed it to be 'ancient' schwannoma. To our knowledge, this is the second reported case of an abdominal wall ancient schwannoma in the medical literature.

Key words: Schwannoma, abdominal wall, magnetic resonance imaging.

INTRODUCTION

Schwannoma or neurilemmoma are uncommon tumors that arise from nerve sheath, and most frequently affect the extremities, trunk, head and neck areas. These tumors are completely benign and are very often an incidental finding. Their presentation in the abdominal wall is extremely rare and we came across only very few reports (Bhatia et al., 2010) in medical research database and to our knowledge, this is the second reported such case.

CASE REPORT

A 29-year-old young woman presented to the surgical out patient's department complaining of a painless lump in the left upper abdomen since 10 months. She also stated that the lump was gradually increasing in size. There was no history of trauma, anorexia, weight loss or paresthesia. There was no family history of the similar complaint. On physical examination, the lump measured 6 cm transversely and was firm, non tender, and sharply demarcated. It was not fixed to the skin of the anterior abdominal wall. On contracting the muscles of the anterior abdominal wall, it became less apparent and associated with restriction of movement.

All routine laboratory tests were within normal limits.

On ultrasound, the mass was encapsulated, solid, flat, and heterogeneous and was located in the anterior abdominal wall. It was hypovascular on color flow (Figures 1 and 2). Magnetic resonance imaging (MRI) was performed which showed a solid, heterogeneous mass arising in the abdominal wall. It was hypointense on T1 and heterogeneously hyperintense on T2, and fat suppressed sequences suggesting cystic degeneration (Figures 3 to 5). A radiological diagnosis of neurofibroma was made.

The tumor was completely resected *en bloc* and sent for histopathology. Macroscopically, the tumor was lobulated and pale yellow in color (Figures 6 and 7). Microscopically, it was composed of hypocellular and hypercellular areas. There was nuclear pallisading (Figures 8 and 9), although no mitotic figures were seen. Immunohistochemistry showed that the spindle cells were strongly positive for S100 protein (Figure 10) and a final diagnosis of benign 'Ancient' schwannoma was made. No evidence of malignancy or dysplasia was seen. The patient was discharged in good general condition and is now asymptomatic.

Consent

Written informed consent was obtained from the patient for publication of this case report and any accompanying image

*Corresponding author. E-mail: dranujmish@yahoo.com. Tel: +218-021-3620188. Fax: +218-021-3620189.

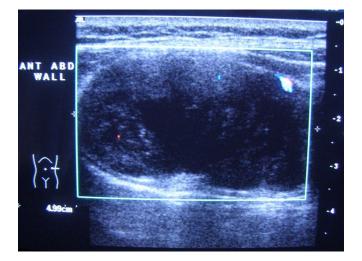

Figure 1. Color flow showing hypovascularity of the mass.

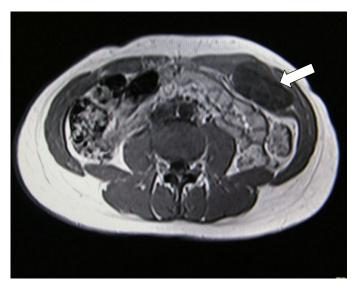

Figure 3. T1W MRI shows encapsulated superficial mass with marked heterogeneity and patchy hypointense foci (arrow) suggesting cystic degeneration.

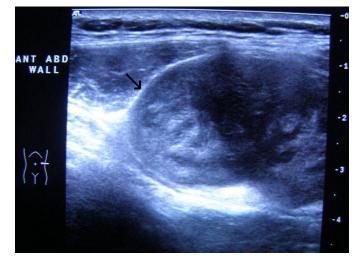

Figure 2. B-mode ultrasound shows the well-encapsulated mass in anterior abdominal wall (arrow).

DISCUSSION

Ancient schwannoma is a rare ectodermal neoplasm arising from the nerve sheath that encases axons. Neurofibromas and schwannomas are benign peripheral nerve sheath tumors that occur as isolated sporadic lesions, but have their major clinical impact on the neurocutaneous diseases, neurofibromatosis I and II.

Schwannomas are also known as neurilemmoma. These occur most often in adult females (White et al., 1990) and are usually solitary. Up to 20% of cases are associated with neurofibromatosis Type 1 (Theodosopoulos et al., 2008). They usually have predilection for head, neck and flexor surface of extremities. However, there have been sporadic cases of these tumours arising in the porta hepatis (Park et al., 2006), retroperitoneum, pelvis, adrenals, kidneys and vagina (Dane et al., 2010). Origin in the intercostal nerves can sometimes mimic a liver tumor (Shih et al., 2009) or a malignant tumor (Urakawa et al., 1993). Most schwannomas arise from the nerve sheath of large peripheral nerves and occur below or at the level of the subcutaneous fat layer, even when they appear superficially. In the skin, schwannomas generally do not interfere with nerve conduction but when become large, can compress the nerve of origin, causing pain or dysaesthesia (Hide et al., 2000). Considering the lack of symptoms and the superficial location of the schwannoma in our patient, it may have been derived from a terminal cutaneous nerve. We suggest that the cystic degeneration may have contributed to a gradual increase in size of the tumor.

Ancient schwannomas are a subtype of classic schwannomas with a predominance of degenerative including cyst formation, calcification. changes hemosiderin deposition, interstitial fibrosis, and vascular hyaline degeneration (Giglio et al., 2002). They show spindle cells with focal nuclear palisading patterns (Theodosopoulos et al., 2008) arranged in distinctive dense (Antoni A) and loose (Antoni B) areas (Theodosopoulos et al., 2008; Giglio et al., 2002). The term 'ancient' was used as a description for the degenerative changes apparent on microscopy (Ackerman and Taylor, 1951; Dodd et al., 1999).

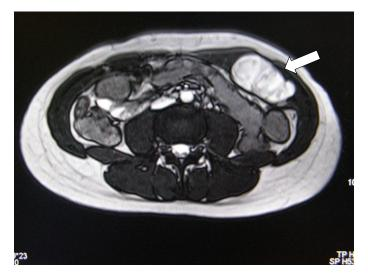

Figure 4. T2W MRI clearly delineates the capsule of the lesion and internal morphology (arrow).

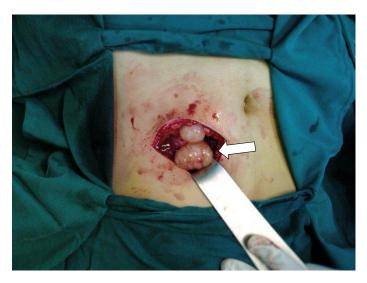

Figure 6. Per operative picture shows the superficial location of the mass (arrow).

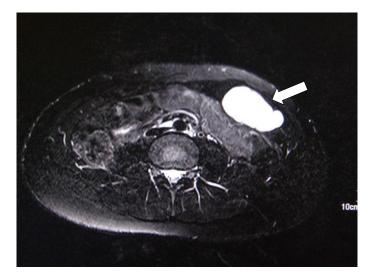

Figure 5. The lesion is markedly hyperintense on fat-suppressed MRI suggesting degeneration (arrow).

These lesions, on computerized tomography (CT) scan and MRI, appear homogenously solid while the 'ancient' type has heterogeneous morphology. Schwannoma show intense enhancement with contrast while the 'ancient' schwannoma would enhance non-uniformly but shows marked hyperintensity on T2 sequence characteristic of cystic degeneration as in our patient. Histologically, these lesions are well encapsulated, the capsule being derived from the nerve of origin. Schwannomas are composed of typical densely cellular areas (Antoni type A) alternating with myxoid, edematous areas (Antoni type B).

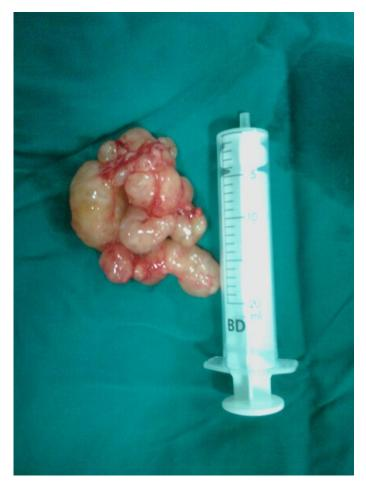

Figure 7. Excised tumor.

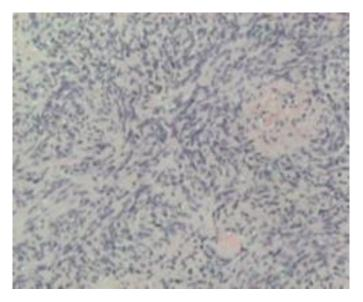

Figure 8. Microscopic appearance of tumour showing Antoni A pattern with nuclear pallisading [Hematoxylin and eosin stain (H & E staining)].

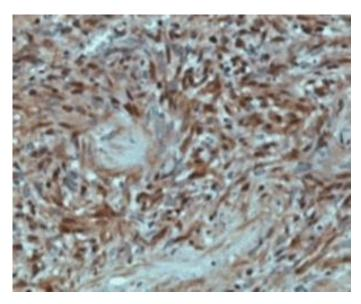

Figure 10. Immunohistology slide confirming the diagnosis of schwannoma.

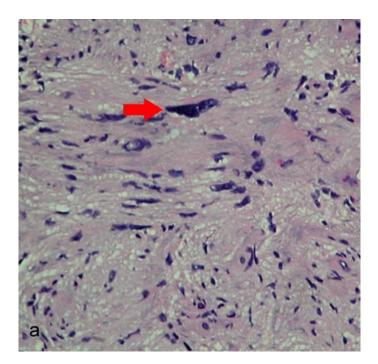

Figure 9. Spindle cells in an Antoni type A area; red arrow indicates a large bizarre hyperchromatic nucleus.

As the schwann cell proliferation is along the nerve, the nerve of origin is displaced to the periphery of tumor. Schwannomas react strongly with S100 protein, and immunohistochemistry can be used to aid diagnosis and to differentiate them from malignant peripheral nerve sheath tumors (Mikami et al., 2000). Presence of hyperchromatic cells and atypia may cause suspicion for malignancy, and immunohistochemistry in such situations is useful.

The treatment of choice is surgical excision. Recurrence of schwannomas has been reported in literature although some argue that malignant lesions may arise *de novo* (White et al., 1990). It is possible that recurrence after excision may be due to incomplete resection (Rogatsch et al., 2001). Recurrence at a distant site has also been reported (Kataoka et al., 2005).

In this study, we have presented the second reported case of an abdominal wall 'ancient' schwannoma and discussed its clinical, radiological and pathological features. This condition may not be as uncommon as yet considered.

ACKNOWLEDGEMENT

The authors would like to thank the patient for allowing the sharing of her case in a medical journal. Written consent was obtained from the patient for publication of study.

REFERENCES

Ackerman LV, Taylor FH (1951). Neurogenous tumours within the thorax: a clinicopathological evaluation of forty-eight cases. Cancer

4(4):669-91.

- Bhatia RK, Banerjea A, Ram M, Lovett EB (2010). Benign ancient Schwannoma of the abdominal wall: An unwanted birthday present. BMC Surg. 10:1.
- Dane B, Dane C, Basaran S, Erginbas M, Cetin A. (2010). Vaginal Schwannoma in a case with uterine myoma. Ann. Diagn. Pathol.14(2):137-9.
- Dodd LG, Marom EM, Dash RC, Matthews MR, McLendon RE (1999). Fine-needle aspiration cytology of "Ancient" Schwannoma. Diagn. Cytopathol. 20(5):307-11.
- Giglio M, Giasotto V, Medica M, Germinale F, Durand F, Queirolo G, Carmignani G (2002). Retroperitoneal ancient schwannoma: Case report and analysis of clinico-radiological findings. Ann. Urol. 36(2):104-6.
- Hide IG, Baudouin CJ, Murray SA, Malcolm AJ (2000). Giant ancient schwannoma of the pelvis. Skeletal Radiol. 29(9):538-542.
- Kataoka D, Nonaka M, Yamamoto S, Kawada T, Takaba T, Kunimura T (2005). [Multiple synchronous intrathoracic neurilemmomas who had a past history of neurilemmoma on the abdominal wall; Report of a case]. Kyobu Geka. 58(2):158-60.
- Mikami Y, Hidaka T, Akisada T, Takemoto T, Irei I, Manabe T (2000). Malignant peripheral nerve sheath tumor arising in benign ancient schwannoma: A case report with an immunohistochemical study. Pathol. Int. 50:156-161.

- Park MK, Lee KT, Choi YS Shin DH, Lee JY, Lee JK, Paik SW, Ko YH, Rhee JC (2006). A case of benign schwannoma in the porta hepatis. Korean J. Gastroenterol. 47(2):164-7.
- Rogatsch H, Bartsch G, Stenzi A (2001): Treatment of giant ancient pelvic schwannoma. Techniques Urol. 7(4):296-298.
- Shih YC, Chen YL, Fang HY Wu CY, Lin YC, Lin YM (2009). Schwannoma mimicking liver tumor. Thorac. Cardiovasc. Surg. 57(7):436-9.
- Theodosopoulos T, Stafyla VK, Tsiantoula PK (2008): Special problems encountering surgical management of large retroperitoneal schwannomas. World J. Surg. Oncol. 6:107.
- Urakawa T, Kawakita N, Nagahata Y (1993). A case of benign schwannoma of the thoracic wall mimicking a malignant tumor. Kobe J. Med. Sci. 39(4):123-31.
- White W, Shiu MH, Rosenblum MK Erlandson RA, Woodruff JM (1990). Cellular schwannoma: A clinicopathological study of 57 patients and 58 tumors. Cancer 66(6):1266-75.